

Available online at www.sciencerepository.org

Science Repository



Case Report

Intraoperatively Diagnosed Double Cystic Duct During Laparoscopic Cholecystectomy: A Case Report of a Surgical Dilemma for the Operating Surgeons

Ali Alenezi, Athary Saleem*, Hamad Alajmi, Dalal Al Husainan, Odai Al Shadifat and Ahmed Bader

Department of General Surgery, Al-Adan Hospital, Kuwait

ARTICLE INFO

Article history:

Received: 6 March, 2024

Accepted: 2 April, 2024

Published: 16 April, 2024

Keywords:

Double cystic duct
common bile duct
cholecystectomy
case report

ABSTRACT

Introduction and Importance: A double cystic duct with a single gallbladder is one of the extremely uncommon variations of the cystic duct and only a few cases were reported in literature.

Case Presentation: A 33-year-old female, with an unremarkable medical history, presented to the emergency department with a 2-day history of right upper quadrant abdominal (RUQ) pain. The abdominal pain was gradually increasing in intensity radiating to the back and was associated with anorexia and multiple episodes of vomiting. Abdominal examination revealed RUQ pain and tenderness. Abdominal ultrasonography was performed, showing a markedly distended gallbladder with evidence of a few calculi one of which was impacted at the neck. laparoscopic cholecystectomy was done within 2 days of admission during which another luminal structure was identified that suggested a double cystic duct.

Clinical Discussion: Anomalies of the biliary tree are common with the classical anatomical picture presenting in only 33% of cholecystectomy cases. However, the presence of a double cystic duct is a rare variation, especially in the case of a single gallbladder. The identification of such anomaly can be achieved preoperatively using imaging modalities or it can be identified during the surgical procedure itself. such identification reduces the chances of postoperative comorbidities.

Conclusion: Pre-operative identification of biliary tract anomalies by different imaging modalities is limited. Hence the importance of cautiousness and achieving a proper critical view of safety intra-operatively to prevent possible complications intra- and post-operatively. Our case report emphasizes the diagnostic and surgical challenges of the double cystic duct.

© 2024 Athary Saleem. Hosting by Science Repository.

Introduction

The biliary tree anatomical abnormalities are predictors of high susceptibility to ductal injuries and surgical complications. Of these anomalies, congenital defects of the extrahepatic biliary duct system are documented [1]. The development of a double cystic duct with a gallbladder is one of the extremely uncommon variations of the cystic duct [1, 2]. Statistically, only a few cases were reported in the literature [2]. The preoperative diagnosis of the abnormal anatomy of the cystic duct is challenging [2, 3].

Here we highlight a 33-year-old female patient, who performed laparoscopic cholecystectomy, and duplication of the cystic duct was detected intraoperatively.

Case Presentation

A 33-year-old female, with an unremarkable past medical history, presented to the emergency department with 2 days of history of right upper quadrant (RUQ) abdominal pain. The abdominal pain was gradually increasing in intensity radiating to the back and was associated with anorexia and multiple episodes of vomiting. Initially, the vomitus content was food then progressed to yellowish secretions.

*Correspondence to: Athary Saleem, Department of General Surgery, Al-Adan Hospital, Kuwait; E-mail: atharysaleem@gmail.com

There were no changes in bowel habits or urinary manifestations. No evidence of fever or jaundice was documented. Physical examination revealed an alert, conscious, and oriented patient. Upon the abdominal examination, there was RUQ pain and tenderness, epigastric tenderness,

and negative Murphy’s sign. No rebound tenderness or abdominal distention was detected. Laboratory investigations of the patient are mentioned in (Table 1). A plain abdominal X-ray showed insignificant findings (Figure 1).

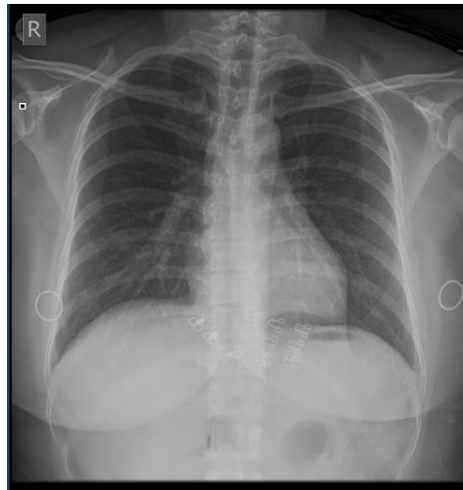

Figure 1: Chest and abdominal X-ray.

Table 1: Patient’s vital signs and laboratory investigations on admission

Patient’s vital signs		Hematology		Coagulation	
GCS	15/15	WBC	12.8	PT	13.70
BP	122 /80 mmHg	Hb	139	PT-INR	1.060
HR	72 bpm	Platelets	323	APTT-A	26.40
RR	19	Neutrophils	10.80	APTT-A Ratio	0.82
SPO ₂	99 % on room air	Lymphocytes	1.68	Amylase	98
Body temperature	37 °C	Monocytes	0.29	Albumin	45.5
Total bilirubin	10.8	Eosinophils	0.01	ALT	19
Direct bilirubin	2.11	Basophils	0.01	AST	21
Indirect bilirubin	9	Creatinine	39	ALK-PHOS	50

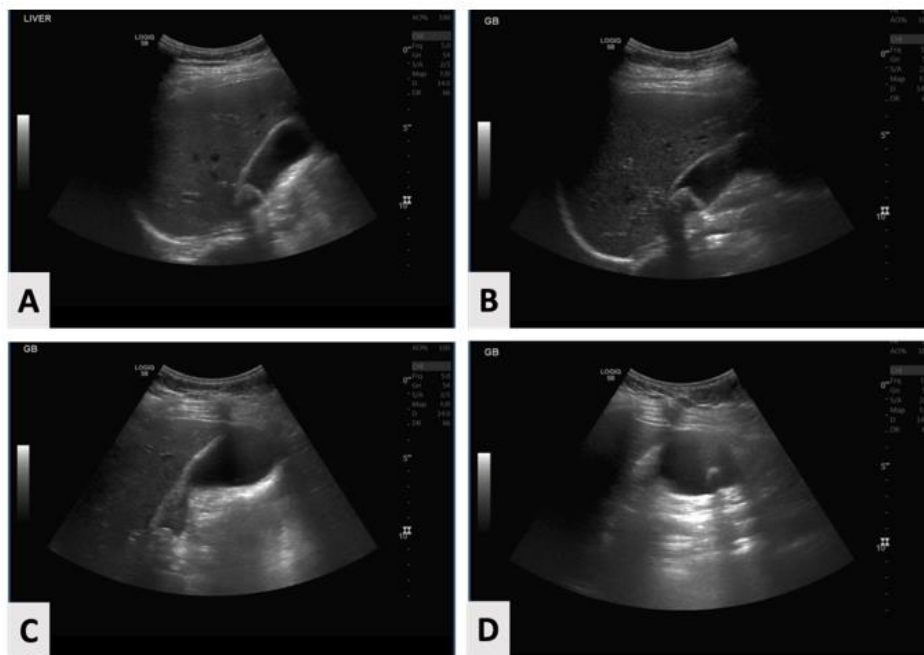

Figure 2: Abdominal ultrasonography. A-D) Showing inflamed gallbladder.

Abdominal ultrasonography was performed, showing a markedly distended gallbladder with evidence of a few calculi. One of the detected calculi was impacted at the neck, measuring 2.4 cm. Also, mild wall thickening and fatty liver were identified, and no pericystic fluid was noted (Figure 2). At this point, acute cholecystitis was diagnosed, and laparoscopic cholecystectomy was decided.

During the procedure, adhesions were noticed over the gallbladder bed, meticulous dissection was done using diathermy and blunt dissection as well, through which a critical view of safety was achieved. Surprisingly, three structures were identified to be connected to the gallbladder, one of which was a cystic artery that was adjacent to the right hepatic artery creating a challenge to separate it from the liver bed, the other luminal

structure was seen arising between the rt hepatic duct and the gallbladder. Lastly, a third structure was arising between the GB and the CBD. The decision was to safely clip using hemilock over the two luminal structures connected to the biliary tree. Furthermore, an endoclip is placed over the cystic artery achieving hemostasis. Grossly, the resected inflamed gallbladder measured 10 × 4 cm with a wall thickness of 0.5 cm. The specimen was sent for a histopathology study that revealed acute on top of chronic cholecystitis with reactive atypia (Figure 3). MRCP arranged, revealed that the gallbladder was surgically removed with no definite abnormalities (Figure 4). The postoperative period was uneventful and discharged home on postoperative day 2 with normal labs.

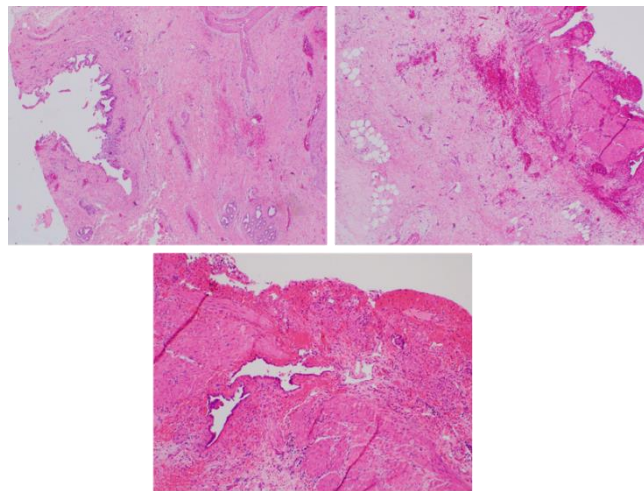

Figure 3: Histopathology slides.

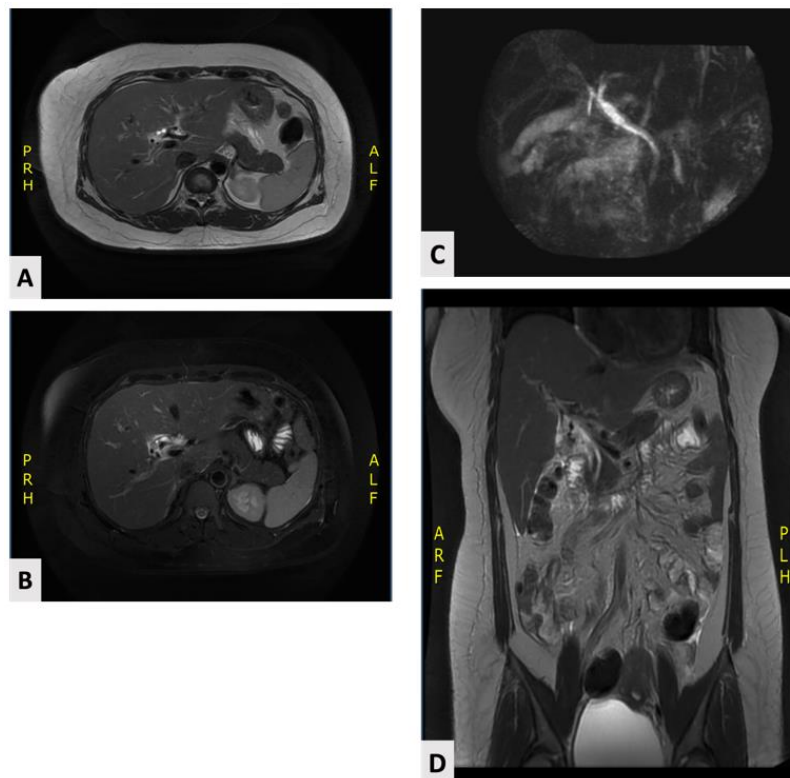

Figure 4: MRCP showed unremarkable study. A & B) Axial views. D) Coronal view.

Discussion

Anomalies of the biliary tree are common with the classical anatomical picture presenting in only 33% of cholecystectomy cases [4]. The first records of anatomical anomalies of the gallbladder date back to 1926 [5]. However, the presence of a double cystic duct is a rare variation especially in the case of a single gallbladder as it is associated with a double gallbladder 80% of the time [1, 4, 6]. Double cystic ducts can be classified into three different types according to the configuration of the ducts [1, 4-7]. The first type is the (Y) variant. In this type of configuration, both the primary and the accessory cystic ducts unite to form a common channel that drains into the common hepatic duct. The second type that the current patient had is the (H) variant in which the accessory cystic duct drains separately into either the left, right, or common hepatic duct (CHD) [1, 4-7]. The third type variant is the trabecular type, in which the accessory cystic duct enters the substance of the liver directly [1, 4-7].

Identifying anomalies in the biliary duct system plays an important role in avoiding postoperative complications. Imaging modalities such as magnetic resonance cholangiopancreatography (MRCP) and helical CT facilitate the detection of any anomalies preoperatively and intraoperative confirmation can be achieved by the use of cholangiography [3]. However, preoperative diagnosis of double cystic duct was only reported in only three cases found in the literature with the majority of cases being diagnosed intraoperatively [1, 4-7].

Our case was a double cystic duct originating from a single gallbladder drained by a separate opening to the right hepatic duct. The diagnosis was made intraoperatively. Reporting such cases highlights the importance of identifying anatomical variants such as double cystic duct in order to avoid postoperative morbidity such as bile leak.

Conclusion

Pre-operative identification of biliary tract anomalies by different imaging modalities is limited. Hence the importance of cautiousness for any variations intra-operatively to prevent possible complications intra- and post-operatively. Our case report emphasizes the diagnostic and surgical challenges of the double cystic duct.

Funding

None.

Ethical Approval

Not applicable.

Consent

Written informed consent was obtained from the patient to publish this case report and accompanying images. On request, a copy of the written consent is available for review by the Editor-in-Chief of this journal.

Research Registration

Not applicable.

Provenance and Peer Review

Not commissioned, externally peer-reviewed.

Author Contributions

Ali Alenezi: Paper writing, editing, and literature review. Athary Saleem: Paper writing, editing, and manuscript drafting. Hamad Alajmi: Paper writing and editing. Dalal Al Husainan: Paper writing and editing. Odai Al Shadifat: Picture editing and assisting in surgery. Ahmed Bader: Performed surgery, supervision, and final approval.

Guarantor

Ali Alenezi, M.D., General Surgery Department, Al-Adan Hospital, Kuwait. E-mail: ali_a.alenezi@hotmail.com.

REFERENCES

1. Abdelsalam AM, Elansary AMSE, Mohamed AMI (2021) A case report of double cystic duct during laparoscopic cholecystectomy in patient with chronic calculous cholecystitis. *Int J Surg Case Rep* 78: 116-119. [[Crossref](#)]
2. Lim S, Kim CH, Paik KY, Kim W (2020) Double cystic duct without being aware of the anatomic anomaly during laparoscopic cholecystectomy: The first case of reverse Y type anomaly. *Hepatobiliary Pancreat Dis Int* 20: 201-202. [[Crossref](#)]
3. Fujii A, Hiraki M, Egawa N, Kono H, Ide T et al. (2017). Double cystic duct preoperatively diagnosed and successfully treated with laparoscopic cholecystectomy: a case report. *Int J Surg Case Rep* 37: 102-105. [[Crossref](#)]
4. Huston TL, Dakin GF (2008) Double cystic duct. *Can J Surg* 51: E9-E10. [[Crossref](#)]
5. Munie S, Nasser H, Go PH, Rosso K, Woodward A (2019) Case report of a duplicated cystic duct: a unique challenge for the laparoscopic surgeon. *Int J Surg Case Rep* 56: 78-81. [[Crossref](#)]
6. Salih AM, Kakamad FH, Mohammed SH, Salih RQ, Habibullah IJ et al. (2017) Double cystic duct, a review of literature with report of a new case. *Int J Surg Case Rep* 38: 146-148. [[Crossref](#)]
7. Nakasugi H, Kobayashi S, Sakamoto K, Inayoshi T, Matsumura M et al. (1995) A case of double cystic duct with cholecystolithiasis treated by laparoscopy. *Journal of Hepato-Biliary-Pancreatic Surgery* 2: 68-71.